Cancer
Prevention
Research

Research Article

Understanding the Premalignant Potential of Atypical Hyperplasia through Its Natural History: A Longitudinal Cohort Study

Lynn C. Hartmann[1], Derek C. Radisky[6], Marlene H. Frost[1], Richard J. Santen[7], Robert A. Vierkant[2], Lorelle L. Benetti[2], Yaman Tarabishy[8], Karthik Ghosh[3], Daniel W. Visscher[4], and Amy C. Degnim[5]

Abstract

Atypical hyperplasia is a high-risk premalignant lesion of the breast, but its biology is poorly understood. Many believe that atypical ductal hyperplasia (ADH) is a direct precursor for low-grade ductal breast cancer, whereas atypical lobular hyperplasia (ALH) serves as a risk indicator. These assumptions underlie current clinical recommendations. We tested these assumptions by studying the characteristics of the breast cancers that develop in women with ADH or ALH. Using the Mayo Benign Breast Disease Cohort, we identified all women with ADH or ALH from 1967 to 2001 and followed them for later breast cancers, characterizing side of breast cancer versus side of atypia; time to breast cancer; type, histology, and grade of breast cancer, looking for patterns consistent with precursors versus risk indicators. A total of 698 women with atypical hyperplasia were followed a mean of 12.5 years; 143 developed breast cancer. For both ADH and ALH, there is a 2:1 ratio of ipsilateral to contralateral breast cancer. The ipsilateral predominance is marked in the first 5 years, consistent with a precursor phenotype for both ADH and ALH. For both, there is a predominance of invasive ductal cancers with 69% of moderate or high grade. Twenty-five percent are node positive. Both ADH and ALH portend risk for ductal carcinoma *in situ* and invasive breast cancers, predominantly ductal, with two thirds moderate or high grade. The ipsilateral breast is at especially high risk for breast cancer in the first 5 years after atypia, with risk remaining elevated in both breasts long term. ADH and ALH behave similarly in terms of later breast cancer endpoints. *Cancer Prev Res; 7(2); 211–7. ©2014 AACR.*

Introduction

Breast biopsies are performed commonly, for either palpable or more commonly, mammographic concerns. In this latter group, atypical ductal or lobular hyperplasia is diagnosed in 8% to 10% of samples (1). Atypia represents a high-risk premalignant lesion of the breast, conveying a relative risk of approximately 4 for a later breast cancer (1–4) with a cumulative incidence of 29% at 25 years (5, 6). In proposed models of breast carcinogenesis, atypia occupies a bridging position between benign and malignant disease (4, 7, 8). Despite the frequency and high-risk nature of atypia, its biology is still poorly understood. In particular, it is unclear if these lesions represent true precursors or rather, histologic manifestations of a tissue bed at increased risk. Atypical ductal hyperplasia (ADH) is generally considered a direct precursor of low-grade ductal carcinoma *in situ* (DCIS) and thus, low-grade invasive ductal cancer, whereas the precursor(s) of higher-grade DCIS and invasive ductal cancer remain unknown (9–11). Atypical lobular hyperplasia (ALH) is thought to occupy a position in the evolution of lobular carcinoma but is also considered a risk indicator for a later breast cancer in either breast (8, 12, 13). Notably, current clinical recommendations are that ADH lesions should be completely excised whereas ALH lesions found on a core may, as risk indicators, not require excision (14, 15).

Better understanding of the natural history of atypical hyperplasia, ductal, and lobular, will advance both our understanding of breast carcinogenesis and our clinical management of these high-risk patients. If an atypia serves as a direct precursor, one would expect a preponderance of subsequent breast cancers to occur in the same breast, with shared histologic features, perhaps with a shorter time to occurrence. Subsequent carcinoma *in situ* is likely to be more common. By contrast, if an atypia is a risk indicator, later breast cancers should occur with equal frequency in both breasts, with variable histology and time to occurrence.

Authors' Affiliations: Departments of [1]Medical Oncology, [2]Health Sciences Research, [3]Medicine, [4]Laboratory Medicine and Pathology, and [5]Surgery, Mayo Clinic, Rochester, Minnesota; [6]Department of Biochemistry/Molecular Biology, Mayo Clinic, Jacksonville, Florida; [7]University of Virginia Health System, Charlottesville, Virginia; and [8]Washington University, St. Louis, Missouri

Corresponding Author: Lynn C. Hartmann, Mayo Clinic, 200 First Street SW, Rochester, MN 55905. Phone: 507-284-3731; Fax: 507-284-1803; E-mail: hartmann.lynn@mayo.edu

American Association for *Cancer Research*

We previously published the risk factors of a series of 331 women with atypical hyperplasia diagnosed at the Mayo Clinic from 1967 to 1991 (5). Here we have extended our series through 2001 and now report on 698 women with atypia who have been followed an average of 12.5 years for later breast cancers. We present the features of the breast cancers—side of breast cancer versus side of atypia, time to cancer, histologic type of breast cancer versus type of atypia, and grade—so as to further understanding of the nature of both ductal and lobular atypical hyperplasia.

Materials and Methods

Our initial Benign Breast Disease Cohort included all women who had a benign breast biopsy at Mayo Clinic (Rochester, MN), from January 1, 1967 to December 31, 1991 (3). We have subsequently extended the cohort through December 31, 2001, which now includes 13,652 women. For the current report, we identified those women who had histologic findings of atypical hyperplasia on breast biopsy between January 1, 1967 and December 31, 2001. Follow up for breast cancer events (including both invasive cancer and DCIS) and risk factor information were obtained for all women with ADH or ALH, using the Mayo medical record, Mayo Tumor Registry, and a study-specific questionnaire to capture diagnoses made outside the Mayo Clinic system. For the breast cancers, medical records and tissue slides were obtained for review. Our study pathologist verified the histology on cancers diagnosed at other institutions. A diagnosis of ADH or ALH was based on the criteria of Page and colleagues (16, 17) as we have previously reported (5). For each example of atypical hyperplasia, the number of separate foci was determined. Multifocal atypia, as seen on a single slide, required its presence in more than one terminal duct lobular unit as defined by clear separation from another by nonspecialized interlobular stroma (5). The definitions of laterality were: ipsilateral, cancer occurring in the same breast as the atypia biopsy; contralateral, cancer in the opposite breast; and bilateral, the occurrence of cancer in both breasts within 6 months of each other. Invasive breast carcinomas were graded according to the Nottingham criteria of Elston and Ellis (18). Cases of DCIS were classified by nuclear grade as follows: grade 1—tumor cells had small, monotonous nuclei with inconspicuous nucleoli and rare mitoses, usually forming cribriform and/or micropapillary structures; grade 2—tumor cells showed significant nuclear enlargement, with modest pleomorphism and presence of nucleoli with readily identified mitotic activity; and grade 3—the involved ducts generally showed prominent comedo type necrosis and tumor cells showed marked nuclear enlargement, often with macronucleoli, and abundant mitotic activity.

Follow up was defined as the number of days from atypia biopsy to date of breast cancer diagnosis, death, or last contact. We estimated relative risks with standardized incidence ratios (SIR) and 95% confidence intervals (CI), dividing observed numbers of incident breast cancers by expected counts. We used the Iowa Surveillance Epidemi-

ology and End Results (SEER) registry as the reference population because of its proximity to the Mayo Clinic catchment area and similar population demographics compared with our cohort (3). We formally assessed heterogeneity in the relative risks across different demographic and histologic attributes using Poisson regression analyses, as described previously (3). We displayed observed and expected event rates using cumulative incidence curves, accounting for the effects of death as a competing risk (19). We compared cancer-related features across type of atypia (ALH vs. ADH), subset to breast cancer events, using χ^2 tests for categorical variables and t tests for continuous variables.

The study protocol, including patient contact and follow-up methods, was approved by the Mayo Clinic Institutional Review Board with methods previously described (3, 5).

Results

This cohort of 698 women with atypical hyperplasia had biopsies performed 1967 to 2001 at the Mayo Clinic. Their risk factors for later breast cancer are displayed in Table 1. In this cohort, there are 330 women with ADH, 327 with ALH, and 32 with both ADH and ALH. Of the 698 women, 101 had a core biopsy for diagnosis whereas the remainder had an excisional biopsy. As we have shown before, and now confirm in a larger cohort, risk of breast cancer is increased in younger women with atypia, those with multiple foci of atypia, and those with less age-related lobular involution (5, 20). As before, a woman with atypia who also has a family history of breast cancer does not experience further elevation of risk, beyond that of the atypia itself.

Over a mean of 12.5 years of follow up (median 12.1 years), 143 (20.4%) of these 698 women developed breast cancer. The cumulative incidence of breast cancer is shown in Fig. 1, revealing a steady increase over time with 29% of these women developing breast cancer at 25 years after atypia biopsy. Characteristics of the 143 women who developed breast cancer are provided in Table 2 and Fig. 2. Regarding side of later breast cancer, the ratio of ipsilateral to contralateral events is approximately 2:1—for both ADH and ALH. Time to breast cancer is displayed in Fig. 2A and Table 2. Comparing the time distributions by 5-year increments for ADH versus ALH, there is no significant difference (Table 2; $P = 0.22$). For all atypias, breast cancers developing within 5 years of the biopsy were more likely to occur in the ipsilateral breast than those developing more than 5 years removed from the atypia (80% vs. 62%, $\chi^2 P = 0.04$). This difference was more pronounced in women with ADH (82% ipsilateral in first 5 years vs. 58% ipsilateral after 5 years, $P = 0.06$) than in those with ALH (74% ipsilateral in first 5 years vs. 64% thereafter, $P = 0.45$; Fig. 2A).

For all the women with atypia, 19% of the breast cancers are ductal carcinoma *in situ* (DCIS), with 81% invasive breast cancers (Fig. 2B and Table 2). Specifically in women with ADH, about 25% of later breast cancers are DCIS, in both the ipsi- and contralateral breast. With ALH, 13% of

Table 1. Risk factors for breast cancer among the 698 women with atypia from the Mayo Benign Breast Disease Cohort

Variable	Group	Number	Expected	Observed	SIR (95% CI)	*P* value
Overall atypia cohort	All atypias	698 (100%)	33	143	4.34 (3.66, 5.12)	
Age at atypia	<45	100 (14.3%)	3	17	5.45 (3.17, 8.73)	0.04
	45-55	233 (33.4%)	11	59	5.43 (4.13, 7.01)	
	>55	365 (52.3%)	19	67	3.54 (2.74, 4.49)	
Type of atypia	ADH	330 (47.9%)	15	60	3.93 (3.00, 5.06)	0.54
	ALH	327 (47.5%)	16	75	4.76 (3.74, 5.97)	
	ADH and ALH	32 (4.6%)	2	7	4.36 (1.75, 8.96)	
Number of atypical foci	1	410 (59.9%)	20	65	3.19 (2.46, 4.07)	<0.001
	2	161 (23.5%)	7	40	5.53 (3.95, 7.53)	
	3+	113 (16.5%)	5	37	7.61 (5.36, 10.49)	
Extent of lobular involution	None	75 (11.4%)	3	21	7.66 (4.74, 11.72)	<0.001
	Partial	428 (65.2%)	21	98	4.63 (3.76, 5.65)	
	Complete	153 (23.3%)	7	14	1.91 (1.04, 3.20)	
Family history of breast cancer	None	372 (59.1%)	18	70	3.91 (3.05, 4.94)	0.23
	Weak	151 (24%)	7	39	5.54 (3.94, 7.57)	
	Strong	106 (16.9%)	6	24	4.19 (2.68, 6.23)	
Calcifications	NO	173 (24.8%)	9	40	4.63 (3.31, 6.31)	0.64
	YES	525 (75.2%)	24	103	4·24 (3·46, 5·14)	

SIR, standardized incidence ratio comparing observed number of breast cancer events to those expected based on Iowa SEER data; *P*-value, test for heterogeneity of SIR across levels of given characteristic. Family history criteria: strong = 1 first-degree relative (FDR) with breast cancer before age 50, or 2 or more relatives with breast cancer, with at least one a FDR; weak = any lesser degree of family history.

the later breast cancers are DCIS versus 87% invasive ($P =$ 0.07 for ADH vs. ALH). Regarding histology of later breast cancers (Fig. 2C and Table 2), for women with ADH, 78% of later breast cancers are ductal, and 22% lobular or other histologies. For ALH, 77% of breast cancers are ductal, with 23% lobular or other histologies ($P = 0.14$). These proportions are seen in both the ipsi- and contralateral breasts. The grade of subsequent breast cancers is shown in Fig 2D
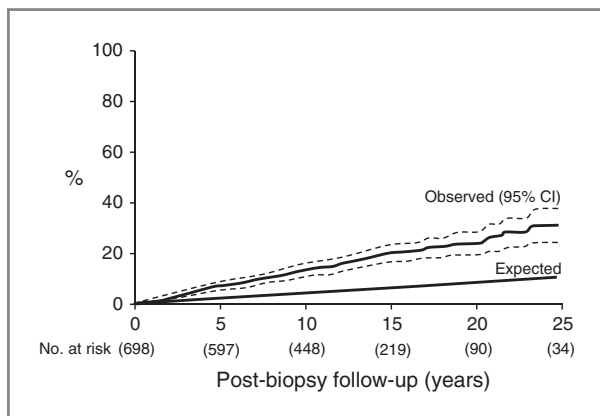
and Table 2. There are 42 women with initial ADH, for whom grade of later breast cancer is known: 31% developed a grade 1 breast cancer, 43% a grade 2, and 26% a grade 3 breast cancer. The figures for the 49 women with ALH and known grade of breast cancer are: 31% grade 1, 53% grade 2, and 16% grade 3 ($P = 0.46$ for ADH vs. ALH).

For the invasive breast cancers, nodal status is known for 95: 75% are node negative, and 25% are node positive. For the invasive breast cancers, mean tumor size is 1.8 cm (SD = 1.6 cm). No differences in these characteristics were observed in the women with ADH versus ALH. The mean time from atypia diagnosis to breast cancer is 10.3 years (SD = 7.7 years).

Discussion

To our knowledge, this is the largest cohort of women with atypical hyperplasia followed long term for later breast cancer events, where central pathology is available for all the original atypia samples and the majority of the subsequent breast cancers. There are sufficient numbers of both ADH and ALH to allow comparisons of their natural histories. In this longitudinal cohort study, we show that ADH and ALH are associated with similar long-term breast cancer outcomes. Women with either ADH or ALH developed breast cancers with a fairly typical distribution of histologies, with ductal cancers predominating. About two thirds of the breast cancers (69%) are moderate or high grade. The cancer risk in the ipsilateral breast is twice that of the contralateral

Figure 1. Cumulative risk of breast cancer over time. Expected breast cancer events were calculated by applying age- and calendar period-stratified person-years of observation to Iowa SEER incidence rates. Observed and expected events cumulated after accounting for death as a competing risk.

Table 2. Characteristics of breast cancers by type of atypia[a]

	ADH (N = 60)	ALH (N = 75)[a]	P value[b]
Breast cancer sidedness			0.79
Missing	2	4	
Bilateral	3 (5.2%)	2 (2.8%)	
Ipsilateral	37 (63.8%)	46 (64.8%)	
Contralateral	18 (31.0%)	23 (32.4%)	
Cancer type			0.07
Missing	1	6	
Invasive	44 (74.6%)	60 (87.0%)	
In situ	15 (25.4%)	9 (13.0%)	
Invasive histology grouping			0.14
Missing	1	6	
Ductal	46 (78.0%)	53 (76.8%)	
Lobular	5 (8.5%)	12 (17.4%)	
Other	8 (13.6%)	4 (5.8%)	
Tumor grade			0.46
Missing	18	26	
Grade 1	13 (31.0%)	15 (30.6%)	
Grade 2	18 (42.9%)	26 (53.1%)	
Grade 3	11 (26.2%)	8 (16.3%)	
Time from benign biopsy to breast cancer			0.22
$\leq$5 y	24 (40.0%)	23 (30.7%)	
6–10 y	19 (31.7%)	18 (24.0%)	
11–15 y	10 (16.7%)	17 (22.7%)	
>15 y	7 (11.7%)	17 (22.7%)	
Nodal status (invasive cancers only)			0.30
Missing	5	4	
Negative	27 (69.2%)	44 (78.6%)	
Positive	12 (30.8%)	12 (21.4%)	
Tumor size (cm) (invasive cancers only)			0·46
N	41	57	
Mean (SD)	1.6 (1.1)	1.9 (1.9)	

[a]Seven cases with concomitant ADH and ALH excluded from table, and one with atypia type unspecified.
[b]P values calculated using χ^2 tests for categorical variables and t tests for continuous variables.

breast. Our observations do not support present assumptions that ADH and ALH have substantively different behaviors. More DCIS may occur in women with ADH than ALH (25% vs. 13%, $P = 0.07$), but numbers are small and this was not statistically significant. Also, in the first 5 years after atypia diagnosis, women with ADH are more likely to have an ipsilateral breast cancer than in later years. Comparing these breast cancers arising in women with a history of either ADH or ALH to breast cancers developing in the general population, the proportion of DCIS, histologic types, and distribution of grade is virtually identical in this cohort to an unselected group of breast cancers present in the Mayo Breast Cancer Tissue Core (personal communication, James N. Ingle, MD, Mayo Clinic, Rochester, MN).

Does a clear pattern emerge pointing toward atypias as direct precursors versus generalized risk indicators? In fact, there are features of both. Features supporting a precursor role include the predilection for cancers in the ipsilateral breast and at earlier time-points in follow-up. In contrast, continued risk over the long term, including contralateral events, with a typical pattern of breast cancer histologies and grades support atypia's role as a generalized risk indicator. Certainly for ADH and ALH, the tissue bed that gave rise to the atypia, namely the ipsilateral breast, is twice as likely to give rise to a later breast cancer, despite routine excision of the atypia. This same predominance of subsequent ipsilateral to contralateral disease is seen following lumpectomy alone for both noninvasive and invasive breast cancer (21, 22). This underscores the biologic relevance of atypia as a premalignant lesion or more precisely, the premalignant nature of the surrounding tissue bed. Other abnormal foci must be present that are either poised to progress to breast cancer or already possess a full malignant phenotype (i.e., occult breast cancers). Especially with the frequency of

Figure 2. A, time to later breast cancer, by side of breast cancer, for women with ADH and ALH. B, type of later breast cancer for women with ADH versus ALH. Either side or type of breast cancer is missing for 2 women with ADH and 9 with ALH. C, histology of later breast cancers in women with ADH versus ALH. Note that 7 mixed ductal lobular invasive cancers are included in the invasive ductal group in women with ADH, and 9 in women with ALH. Either side or histology is missing for 2 women with ADH and 9 women with ALH. D, grade of later breast cancers in women with ADH versus ALH. Both invasive breast cancers and DCIS displayed. Either side or grade is missing for 18 women with ADH and 26 women with ALH.
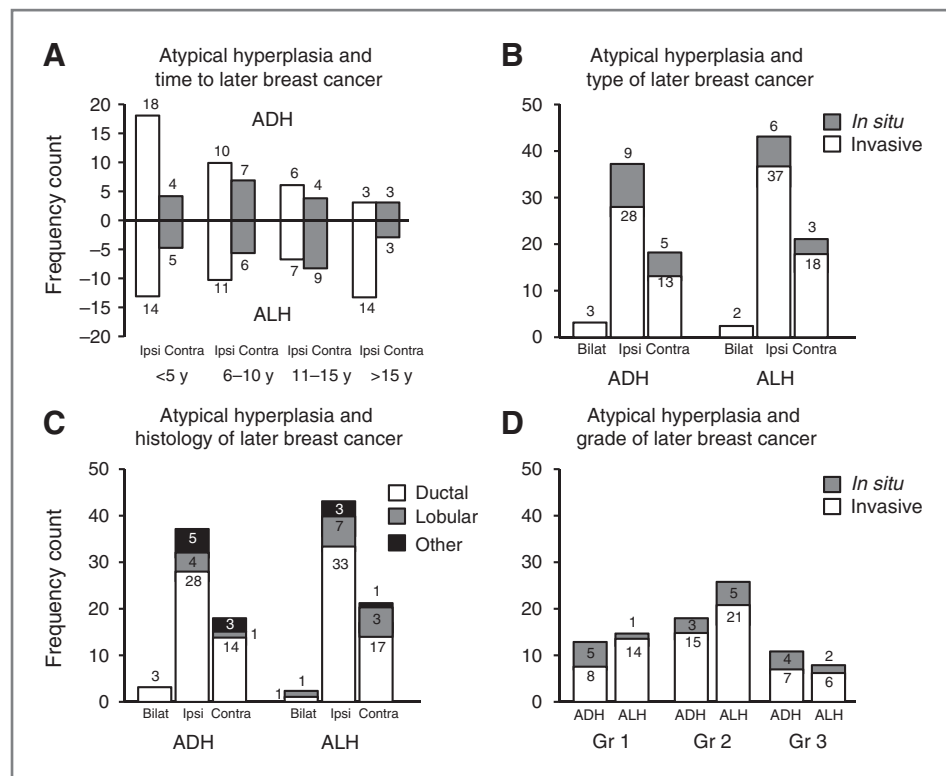
ipsilateral breast cancers in the first 5 years after a diagnosis of atypia and given what is known about growth kinetics of occult tumors (23), the concomitant presence of occult breast cancers seems highly likely. As reported in the NSABP P-1 study, women with atypia who received tamoxifen experienced a 75% reduction in risk of breast cancer at 7 years of follow-up (RR = 0.25; 95% CI, 0.10–0.52), suggesting that in such early follow-up, much of the risk reduction may represent treatment of occult disease (24).

For contralateral breast cancers, or breast cancers that develop much later after the diagnosis of atypia, the increased risk may reflect a persistent microenvironmental effect across the breast tissue (25) as well as the existence of a proposed mutator phenotype (26, 27); comparison of atypical biopsies that give rise to earlier, ipsilateral cancers versus later, contralateral cancers could provide insight into these potential etiologies.

A number of recent studies have been suggested to support a model of breast cancer development in which atypia represents a nonobligate precursor lesion of low-grade DCIS and invasive disease (reviewed in refs. 8 and 28). This concept derives from both genomic and histologic observations. First, many low-grade or better prognosis DCIS and invasive breast cancer are diploid or near-diploid, and frequently contain deletions of chromosome 16q, whereas high-grade or poorer prognosis breast cancer, although generally aneuploid, only rarely have deletions of 16q (29–32). Genomic analyses of women with atypia have revealed that these lesions are generally clonal, with similar genomic alterations to those found in low-grade breast

cancer, including frequent deletions of 16q (30, 33–40). Second, molecular classification methods have provided evidence that estrogen receptor (ER)-positive and ER-negative breast cancer are fundamentally different diseases, with different etiologies (reviewed in refs. 41 and 42), where lower grade and better prognosis breast cancers are generally ER-positive (in the intrinsic classification system, these usually associate with the luminal category), and higher grade/poorer prognosis breast cancers are generally ER-negative (associating with the HER2 and basal categories). That atypias are generally ER-positive (43-44) provides further circumstantial evidence for a role of atypias as a precursor or risk factor for development of lower grade/better prognosis breast cancer.

However, limitations of these models should be noted: breast cancers assigned to intrinsic subtypes still show considerable genetic heterogeneity and differences in clinical outcome (45, 46), and there is evidence that a substantial minority of cancers developing along a low-grade pathway can progress to higher grade, poorer prognosis breast cancer (11, 47). Therefore, defining methods to identify which women with atypia are likely to progress to breast cancer, as well as which of those cancers will be lower or higher grade is now an important clinical objective.

Page and colleagues have reported on a series of 252 women with ALH, 50 of whom developed invasive breast cancer, with two thirds of these cancers occurring in the same breast as the atypia (48). Our findings in ALH mirror this pattern. In addition, we show here that the same predilection for ipsilateral disease is seen in women with

ADH. Regarding characteristics of later breast cancer, Page and colleagues reported that women with ALH tend to develop breast cancer subtypes with good prognosis (49). However, in our series, we see a predominance of invasive ductal cancers developing in women with ALH and ADH, the majority of which are moderate or high grade. In a report from the Nurses' Health Study, Jacobs and colleagues characterized the invasive breast cancers that developed in 14 women with ADH: 11 were ductal and 3 lobular/other. They also characterized 12 invasive breast cancers that developed in women with ALH, with 11 being ductal cancers and one lobular (50). Although theirs was a smaller study, the distributions of histology match those seen in our cohort.

With 327 women with ALH, our report permits more in-depth characterization of this poorly understood population. We found that women with ALH often had higher risk features than those with ADH, including more foci of atypia, younger age and less complete involution (data not shown). In terms of the breast cancers that develop in women with ALH, they are more likely to be invasive, with histologies and grade similar to what is seen in the general population of women. Thus, in our view, ALH and ADH both represent important premalignant entities.

Besides the size of this cohort, and the use of central pathology review, other strengths include information on both side and timing of subsequent breast cancers, and the completeness of follow-up for breast cancer events. A limitation is that this is a single institution study, which could reflect some bias in the findings. The women in our benign breast disease cohort come from the upper Midwest (3). Most biopsies are performed because of a concern detected during regular screening. Included here are only those women for whom atypia was found on biopsy at the Mayo Clinic. Specifically, women referred to Mayo because of a finding of atypia on an outside biopsy are not included. Although it is possible that the finding of atypia could have led to more active screening, in fact the majority of women with benign breast disease are already following annual screening recommendations. Study limitations are that certain subgroups within atypia remain small, restricting our ability to make firm conclusions throughout.

In summary, these findings underscore the importance of both ADH and ALH as premalignant lesions arising in an altered tissue bed. The affected breast is at especially high risk for breast cancer in the first 5 years after diagnosis of breast cancer, with risk remaining elevated in both breasts long term. Both ADH and ALH portend risk for DCIS and invasive breast cancers, predominantly ductal, with two thirds moderate or high grade. These longitudinal data can help to inform clinical management strategies.

Disclosure of Potential Conflicts of Interest

Authors' Contributions

Conception and design: L.C. Hartmann, M.H. Frost, K. Ghosh, D.W. Visscher, A.C. Degnim
Development of methodology: L.C. Hartmann, M.H. Frost, R.A. Vierkant, K. Ghosh, D.W. Visscher, A.C. Degnim
Acquisition of data (provided animals, acquired and managed patients, provided facilities, etc.): L.C. Hartmann, M.H. Frost, D.W. Visscher, A.C. Degnim
Analysis and interpretation of data (e.g., statistical analysis, biostatistics, computational analysis): L.C. Hartmann, M.H. Frost, R.J. Santen, R.A. Vierkant, L.L. Benetti, D.W. Visscher, A.C. Degnim
Writing, review, and/or revision of the manuscript: L.C. Hartmann, D.C. Radisky, M.H. Frost, R.J. Santen, R.A. Vierkant, L.L. Benetti, Y. Tarabishy, K. Ghosh, D.W. Visscher, A.C. Degnim
Administrative, technical, or material support (i.e., reporting or organizing data, constructing databases): L.C. Hartmann, M.H. Frost, Y. Tarabishy, D.W. Visscher, A.C. Degnim
Study supervision: L.C. Hartmann, M.H. Frost, A.C. Degnim

Acknowledgments

Grant Support

References

1. Pearlman MD, Griffin JL. Benign breast disease. Obstet Gynecol 2010;116:747–58.
2. Dupont WD, Page DL. Risk factors for breast cancer in women with proliferative breast disease. N Engl J Med 1985;312:146–51.
3. Hartmann LC, Sellers TA, Frost MH, Lingle WL, Degnim AC, Ghosh K, et al. Benign breast disease and the risk of breast cancer. N Engl J Med 2005;353:229–37.
4. Arpino G, Laucirica R, Elledge RM. Premalignant and in situ breast disease: biology and clinical implications. Ann Int Med 2005;143:446–57.
5. Degnim AC, Visscher DW, Berman HK, Frost MH, Sellers TA, Vierkant RA, et al. Stratification of breast cancer risk in women with atypia: a Mayo cohort study. J Clin Oncol 2007;25:2671–7.
6. Boughey JC, Hartmann LC, Anderson SS, Degnim AC, Vierkant RA, Reynolds CA, et al. Evaluation of the Tyrer-Cuzick (International Breast Cancer Intervention Study) model for breast cancer risk prediction in women with atypical hyperplasia. J Clin Oncol 2010;28:3591–6.
7. Santen RJ, Mansel R. Benign breast disorders. N Engl J Med 2005; 353:275–85.
8. Bombonati A, Sgroi DC. The molecular pathology of breast cancer progression. J Pathol 2011;223:307–17.
9. Wellings SR, Jensen HM. On the origin and progression of ductal carcinoma in the human breast. J Natl Cancer Inst 1973;50:1111–8.
10. Wellings SR, Jensen HM, Marcum RG. An atlas of subgross pathology of the human breast with special reference to possible precancerous lesions. J Natl Cancer Inst 1975;55:231–73.

11. Allred DC, Wu Y, Mao S, Nagtegaal ID, Lee S, Perou CM, et al. Ductal carcinoma *in situ* and the emergence of diversity during breast cancer evolution. Clin Cancer Res 2008;14:370–8.

12. JL Lewis, Lee DY, Tartter PI. The significance of lobular carcinoma in situ and atypical lobular hyperplasia of the breast. Ann Surg Oncol 2012;19:4124–8.

13. Anderson BO, Calhoun KE, Rosen EL. Evolving concepts in the management of lobular neoplasia. J Natl Compr Canc Netw 2006;4: 511–22.

14. Renshaw AA, Cartagena N, Derhagopian RP, Gould EW. Lobular neoplasia in breast core needle biopsy specimens is not associated with an increased risk of ductal carcinoma *in situ* or invasive carcinoma. Am J Clin Pathol 2002;117:797–9.

15. Shah-Khan MG, Geiger XJ, Reynolds C, Jakub JW, DePeri ER, Glazebrook KN. Long-term follow-up of lobular neoplasia (atypical lobular hyperplasia/lobular carcinoma *in situ*) diagnosed on core needle biopsy. Ann Surg Oncol 2012;19:3131–8.

16. Page DL, Dupont WD, Rogers LW, Rados MS. Atypical hyperplastic lesions of the female breast: a long-term follow-up study. Cancer 1985;55:2698–708.

17. Page DL, Rogers LW. Combined histologic and cytologic criteria for the diagnosis of mammary atypical ductal hyperplasia. Hum Pathol 1992;23:1095–7.

18. Elston CS, Ellis IO. Pathological prognostic factors in breast cancer. The value of histological grade in breast cancer: experience from a large study with long term follow up. Histopathology 2002;41:154–61.

19. Gooley TA, Leisenring W, Crowley J, Storer BE. Estimation of failure probabilities in the presence of competing risks: New representations of old estimators. Stat Med 1999;18:695–706.

20. Milanese TR, Hartmann LC, Sellers TA, Frost MH, Vierkant RA, Maloney SD, et al. Age-related lobular involution and risk of breast cancer. J Natl Cancer Inst 2006;98:1600–7.

21. Fisher B, Anderson S, Bryant J, Margolese RG, Deusch M, Fisher ER, et al. Twenty-year follow-up of a randomized trial comparing total mastectomy, lumpectomy, and lumpectomy plus irradiation for the treatment of invasive breast cancer. N Engl J Med 2002;347: 1233–41.

22. Fisher ER, Dignam J, Tan-Chiu E, Costantino J, Fisher B, Paik S, et al. Pathologic findings from the National Surgical Adjuvant Breast Project (NSABP) eight-year update of Protocol B-17: intraductal carcinoma. Cancer 1999;86:429–38.

23. Santen RJ, Yue W, Heitjan DF. Modeling the growth kinetics of occult breast tumors: role in interpretation of studies of prevention and menopausal hormone therapy. Cancer Epidemiol Biomarkers Prev 2012;21:1038–48.

24. Fisher B, Costantino JP, Wickerham DL, Cecchini RS, Cronin WM, Robidoux A, et al. Tamoxifen for the prevention of breast cancer: current status of the national Surgical Adjuvant Breast and Bowel Project P-1 Study. JNCI 2005;97:1652–62.

25. Cichon MA, Degnim AC, Visscher DW, Radisky DC. Microenvironmental influences that drive progression from benign breast disease to invasive breast cancer. J Mammary Gland Biol Neoplasia 2010;15: 389–97.

26. Stephens PJ, Tarpey PS, Davies H, Van Loo P, Greenman C, Wedge DC, et al. The landscape of cancer genes and mutational processes in breast cancer. Nature 2012;486:400–4.

27. Banerji S, Cibulskis K, Rangel-Escareno C, Brown KK, Carter SL, Frederick AM, et al. Sequence analysis of mutations and translocations across breast cancer subtypes. Nature 2012;486:405–9.

28. Lopez-Garcia M, Geyer FC, Lacroix-Triki M, Marchio C, Reis-Filho JS. Breast cancer precursors revisited: molecular features and progression pathways. Histopathology 2010;57:171–92.

29. Chin K, DeVries S, Fridlyand J, Spellman PT, Roydasgupta R, Kuo WL, et al. Genomic and transcriptional aberrations linked to breast cancer pathophysiologies. Cancer Cell 2006;10:529–41.

30. Nordgard SH, Johansen FE, Alnaes GI, Bucher E, Syvanen AC, Naume B , et al. Genome-wide analysis identifies 16q deletion associated with survival, molecular subtypes, mRNA expression, and germline haplotypes in breast cancer patients. Genes Chromosomes Cancer 2008; 47:680–96

31. Natrajan R, Lambros MB, Rodriguez-Pinilla SM, Moreno-Bueno G, Tan DS, Marchio C, et al. Tiling path genomic profiling of grade 3 invasive ductal breast cancers. Clin Cancer Res 2009;15:2711–22.

32. Natrajan R, Weigelt B, Mackay A, Geyer FC, Grigoriadis A, Tan DS, et al. An integrative genomic and transcriptomic analysis reveals molecular pathways and networks regulated by copy number aberrations in basal-like, HER2 and luminal cancers. Breast Cancer Res Treat 2010;121:575–89.

33. Lakhani SR, Collins N, Stratton MR, et al. Atypical ductal hyperplasia of the breast: clonal proliferation with loss of heterozygosity on chromosomes 16q and 17p. J Clin Pathol 1995;48:611–5.

34. Stratton MR, Collins N, Lakhani SR, Sloane JP. Loss of heterozygosity in ductal carcinoma *in situ* of the breast. J Pathol 1995;175:195–201.

35. O'Connell P, Pekkel V, Fuqua SA, Osborne CK, Clark GM, Allred DC. Analysis of loss of heterozygosity in 399 premalignant breast lesions at 15 genetic loci. J Natl Cancer Inst 1998;90:697–703.

36. Amari M, Suzuki A, Moriya T, Yoshinaga K, Amano G, Sasano H, et al. LOH analyses of premalignant and malignant lesions of human breast: frequent LOH in 8p, 16q, and 17q in atypical ductal hyperplasia. Oncol Rep 1999;6:1277–80.

37. Aubele MM, Cummings MC, Mattis AE, Zitzelsberger HF, Walch AK, Kremer M, et al. Accumulation of chromosomal imbalances from intraductal proliferative lesions to adjacent in situ and invasive ductal breast cancer. Diagn Mol Pathol 2000;9:14–9.

38. Gong G, DeVries S, Chew KL, Cha I, Ljung BM, Waldman FM. Genetic changes in paired atypical and usual ductal hyperplasia of the breast by comparative genomic hybridization. Clin Cancer Res 2001;7:2410–4.

39. Larson PS, de las Morenas A, Cerda SR, Bennett SR, Cupples LA, Rosenberg CL. Quantitative analysis of allele imbalance supports atypical ductal hyperplasia lesions as direct breast cancer precursors. J Pathol 2006;209:307–16.

40. Gao Y, Niu Y, Wang X, Wei L, Lu S. Genetic changes at specific stages of breast cancer progression detected by comparative genomic hybridization. J Mol Med (Berl) 2009;87:145–52.

41. Sotiriou C, Pusztai L. Gene-expression signatures in breast cancer. N Engl J Med 2009;360:790–800.

42. Weigelt B, Reis-Filho JS. Histological and molecular types of breast cancer: is there a unifying taxonomy? Nat Rev Clin Oncol 2009;6: 718–30.

43. Shoker BS, Jarvis C, Clarke RB, Anderson E, Hewlett J, Davies MP, et al. Estrogen receptor-positive proliferating cells in the normal and precancerous breast. Am J Pathol 1999;155:1811–5.

44. Barr FE, Degnim AC, Hartmann LC, Radisky DC, Boughey JC, Anderson SS, et al. Estrogen receptor expression in atypical hyperplasia: lack of association with breast cancer. Cancer Prev Res 2011;4: 435–44.

45. Shah SP, Morin RD, Khattra J, Prentice L, Pugh T, Burleigh A, et al. Mutational evolution in a lobular breast tumour profiled at single nucleotide resolution. Nature 2009;461:809–13.

46. Geyer FC, Weigelt B, Natrajan R, Lambros MB, de Biase D, Vatcheva R, et al. Molecular analysis reveals a genetic basis for the phenotypic diversity of metaplastic breast carcinomas. J Pathol 2010;220:562–73.

47. Allred DC, Brown P, Medina D. The origins of estrogen receptor alpha-positive and estrogen receptor alpha-negative human breast cancer. Breast Cancer Res 2004;6:240–5.

48. Page DL, Schuyler PA, Dupont WD, Jensen RA, Plummer WDJr, Simpson JF. Atypical lobular hyperplasia as a unilateral predictor of breast cancer risk: a retrospective cohort study. Lancet 2003;361: 125–9.

49. McLaren BK, Schuyler PA, Sanders ME, Jensen RA, Simpson JF, Dupont WD, et al. Excellent survival, cancer type, and Nottingham grade after atypical lobular hyperplasia on initial breast biopsy. Cancer 2006;107:1227–33.

50. Jacobs TW, Byrne C, Colditz G, Connolly JL, Schnitt SJ. Pathologic features of breast cancers in women with previous benign breast disease. Am J Clin Path 2001;115:362–69.

AAC℞ American Association for Cancer Research

Cancer Prevention Research

Understanding the Premalignant Potential of Atypical Hyperplasia through Its Natural History: A Longitudinal Cohort Study

Lynn C. Hartmann, Derek C. Radisky, Marlene H. Frost, et al.

Updated version	Access the most recent version of this article at: doi:10.1158/1940-6207.CAPR-13-0222

Cited articles	This article cites 50 articles, 9 of which you can access for free at: http://cancerpreventionresearch.aacrjournals.org/content/7/2/211.full#ref-list-1
Citing articles	This article has been cited by 9 HighWire-hosted articles. Access the articles at: http://cancerpreventionresearch.aacrjournals.org/content/7/2/211.full#related-urls

E-mail alerts	Sign up to receive free email-alerts related to this article or journal.
Reprints and Subscriptions	To order reprints of this article or to subscribe to the journal, contact the AACR Publications Department at pubs@aacr.org.
Permissions	To request permission to re-use all or part of this article, use this link http://cancerpreventionresearch.aacrjournals.org/content/7/2/211. Click on "Request Permissions" which will take you to the Copyright Clearance Center's (CCC) Rightslink site.